Ultrasound-Guided Distal Sciatic Nerve Block

Highland General Hospital Division of Emergency Ultrasound

Step I





Supplies for Distal Sciatic Nerve in the Popliteal Fossa

- 1) 20cc lidocaine 1-2% with epi or 0.5% bupivicaine
- 2) Chlorhexidine scrub
- 3) 20-22g 9cm spinal needle
- 4) Transparent transducer cover (optional)

Linear Transducer (high frequency)



В

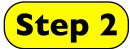



-Basic anatomy

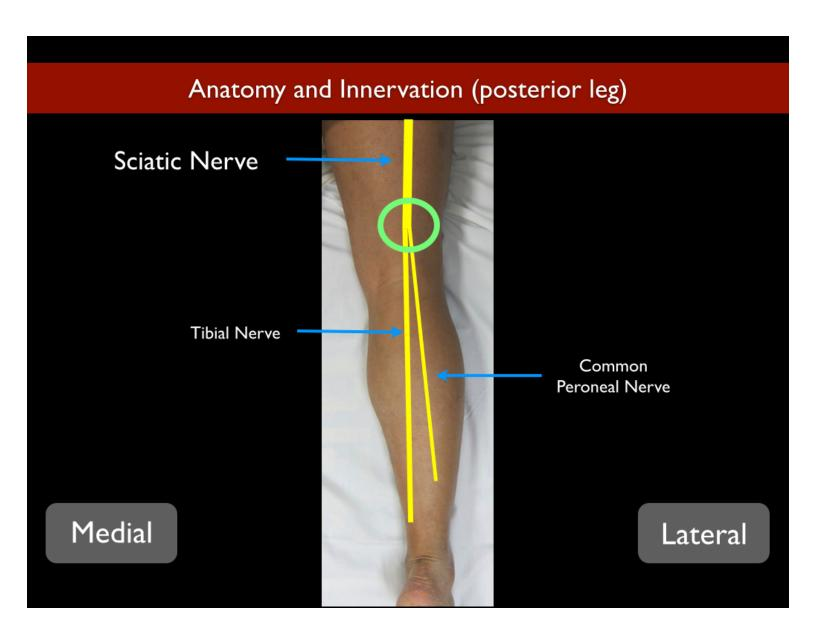

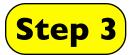



-Innervation and indications

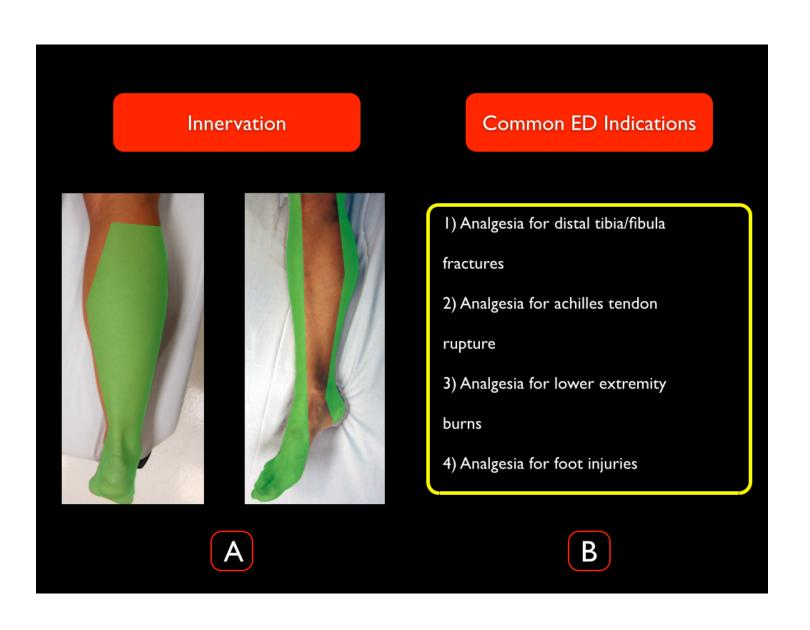

Step 4



- Locate the Distal Sciatic Nerve in the Popliteal Fossa
- Scan cephalic from the popliteal fossa to ensure that the **Tibial** and **Common Peroneal Nerves** join to form the <u>Distal Sciatic Nerve</u>

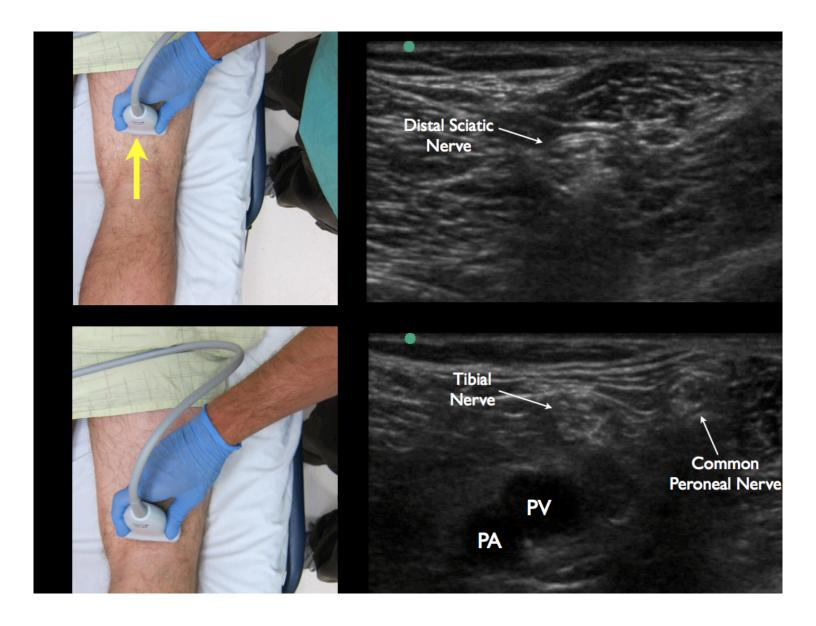

Step 5



- -Lateral to medial approach
- -Ensure a flat angle of entry for clear needle visualization
- -Gently inject NS and anesthetic around the nerve bundle
- -Ideal location for Distal Sciatic Nerve block = junction of Tibial and Common Peroneal Nerves

